



Title: Method for Treating Autoimmune Diseases
Inventor: Hirschman
Application No. 09/316,624
Attorney Docket No. 11530-018-999

1/7

Spontaneous Pain

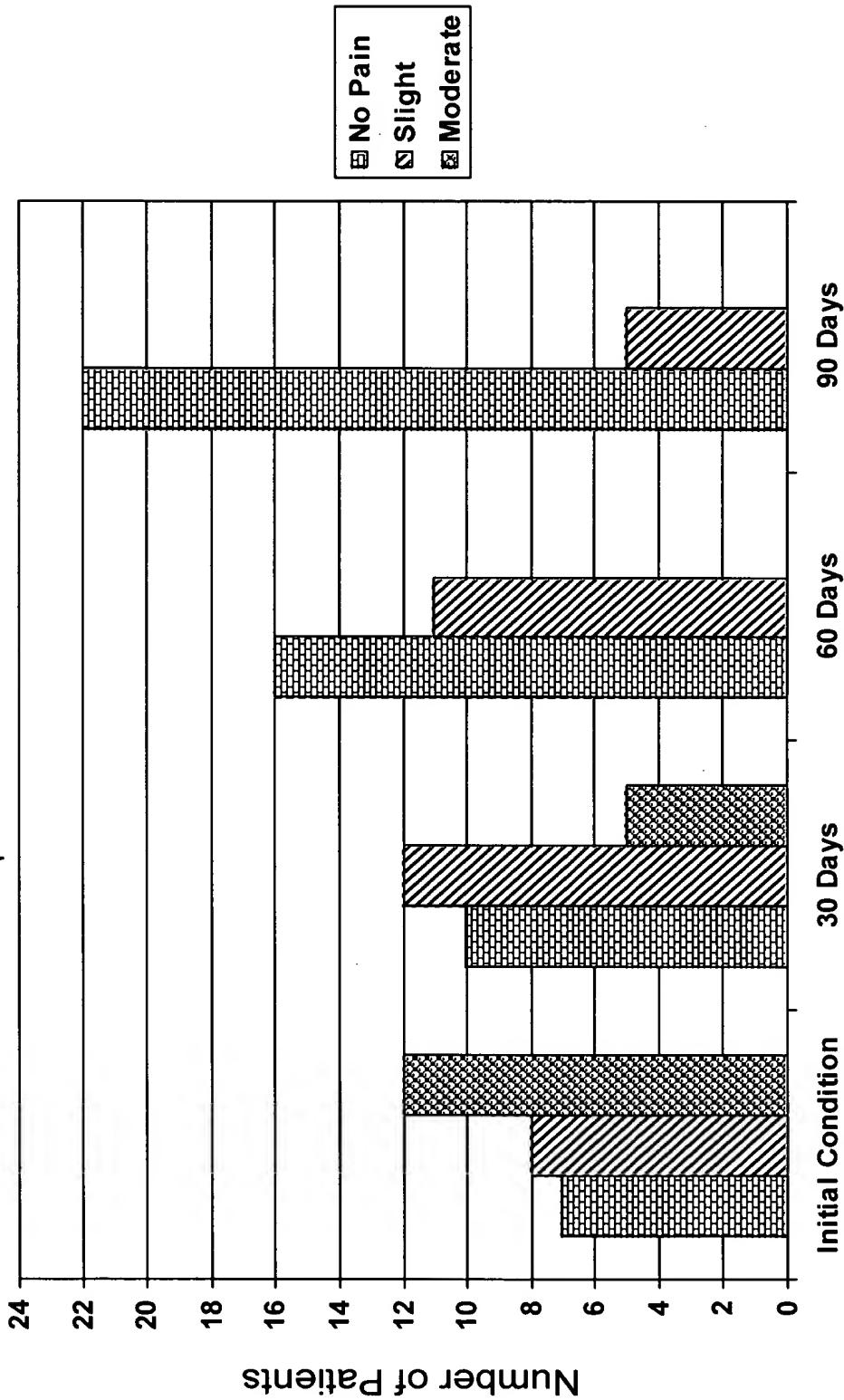

Fig. 1A

Title: Method for Treating Autoimmune Diseases
Inventor: Hirschman
Application No. 09/316,624
Attorney Docket No. 11530-018-999

2/7



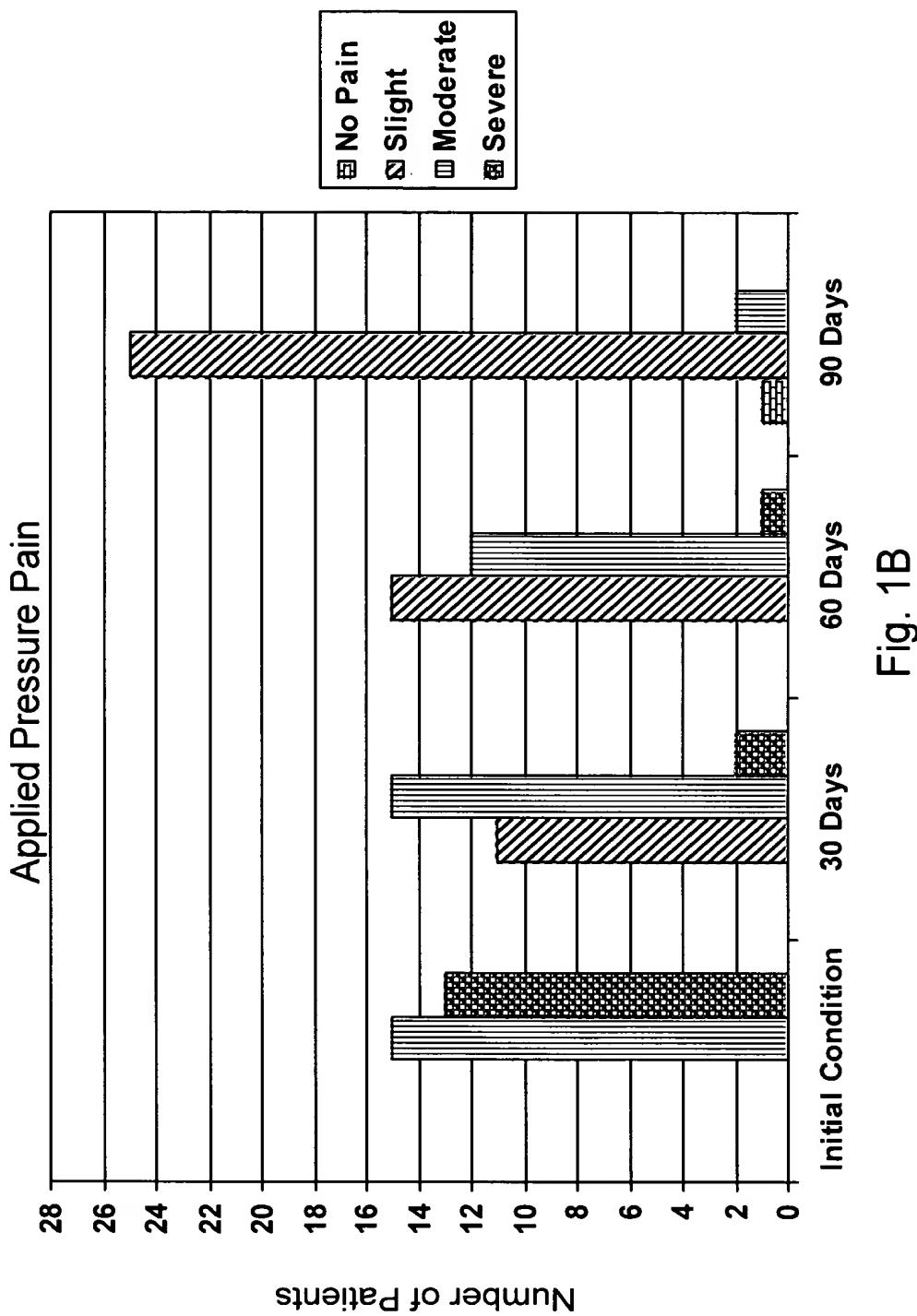

Title: Method for Treating Autoimmune Diseases
Inventor: Hirschman
Application No. 09/316,624
Attorney Docket No. 11530-018-999

3/7

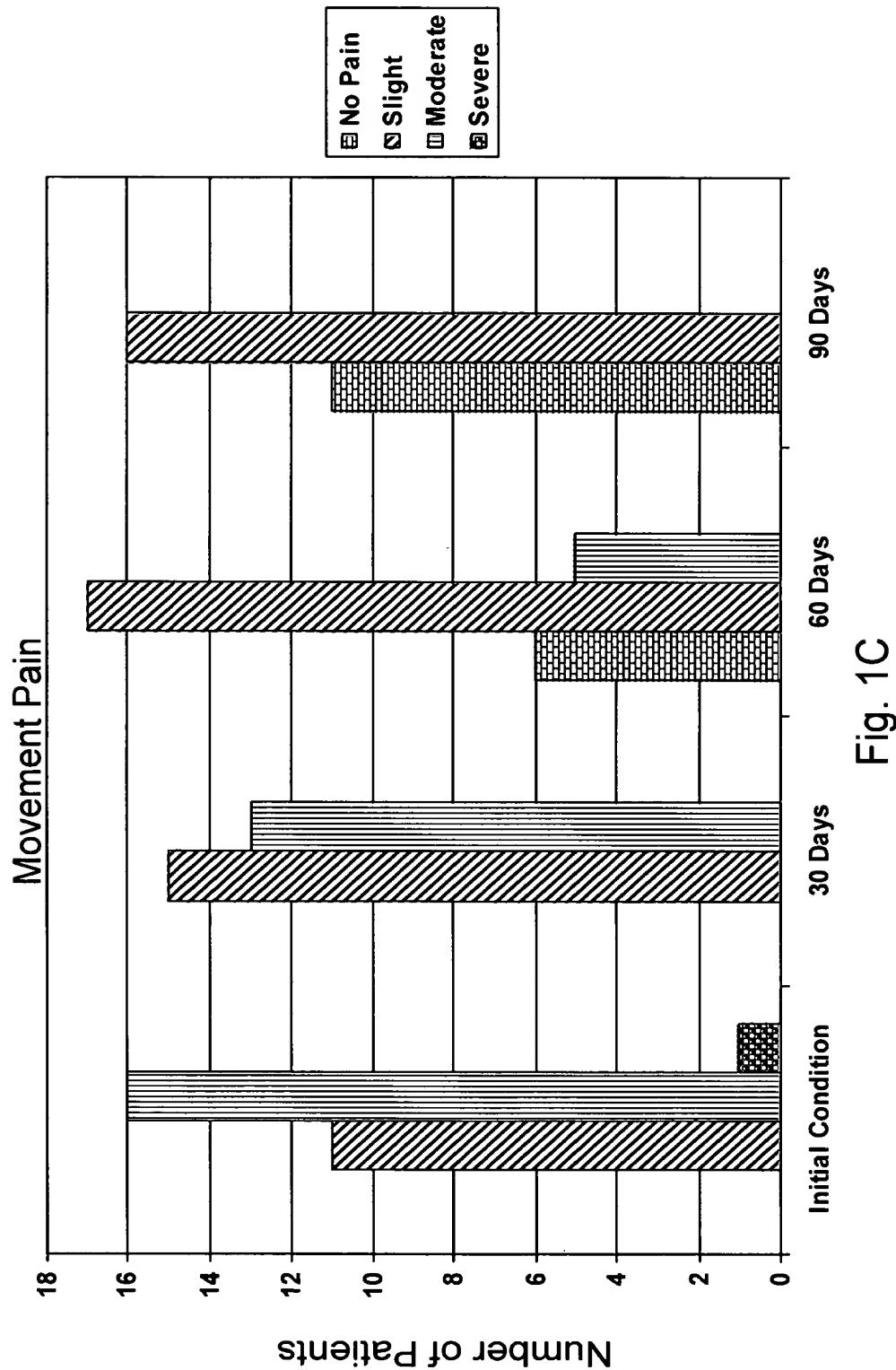

Fig. 1C

Title: Method for Treating Autoimmune Diseases
Inventor: Hirschman
Application No. 09/316,624
Attorney Docket No. 11530-018-999

4/7

Tumefaction of Soft Tissue

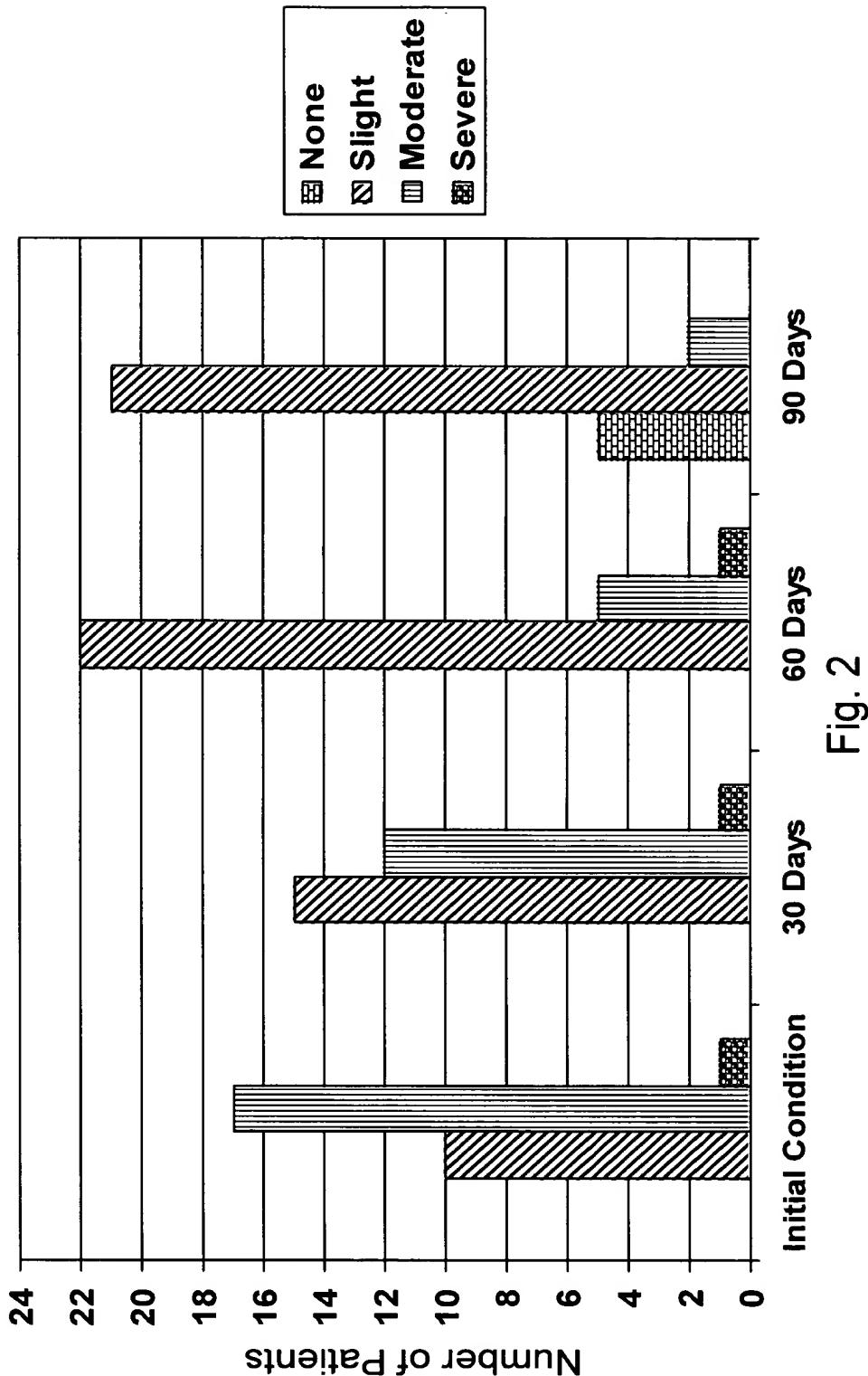

Fig. 2

Title: Method for Treating Autoimmune Diseases
Inventor: Hirschman
Application No. 09/316,624
Attorney Docket No. 11530-018-999

5/7



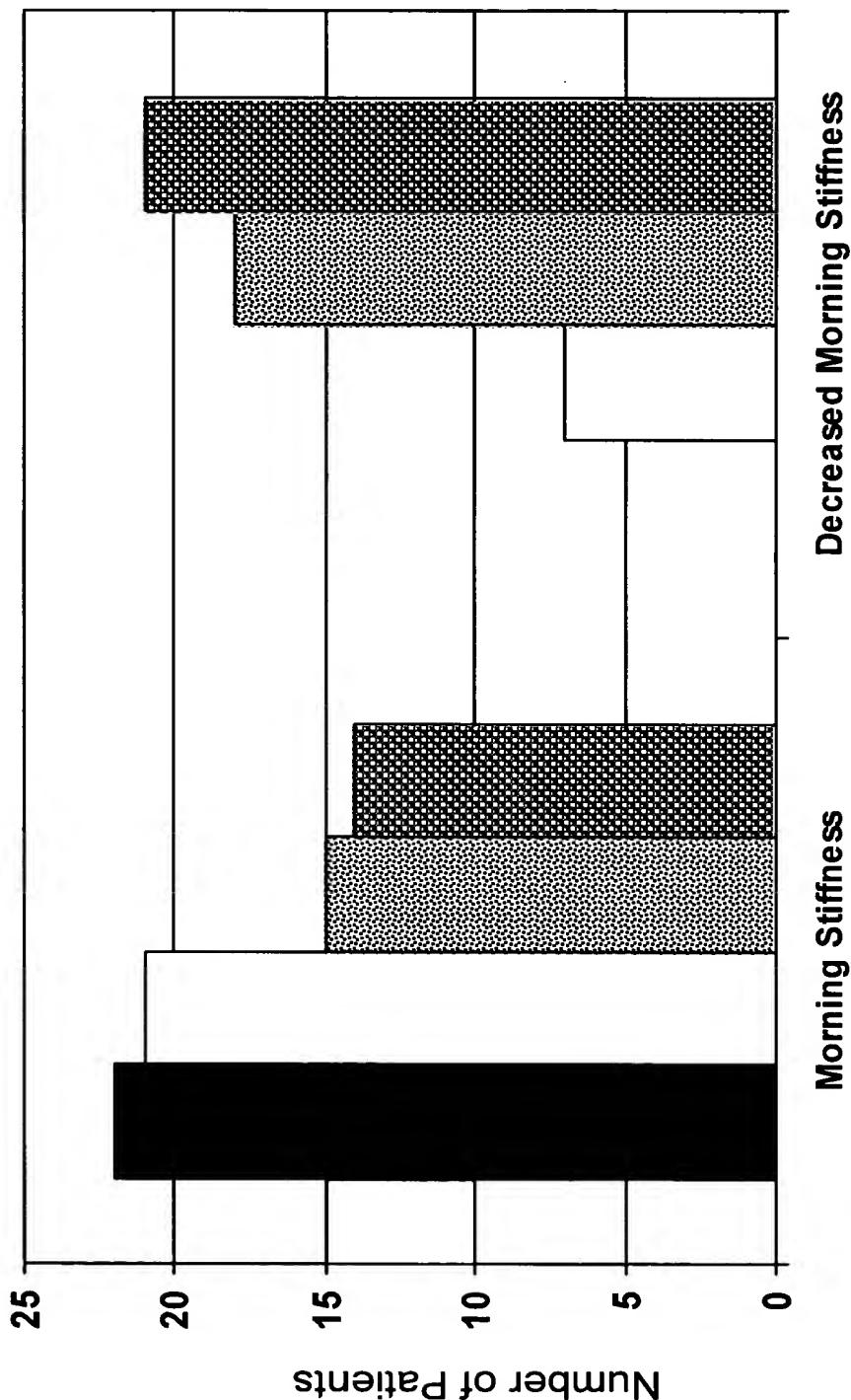

■ Pre-Treatment □ 30 Days ■ 60 Days ■ 90 Days

Fig. 3

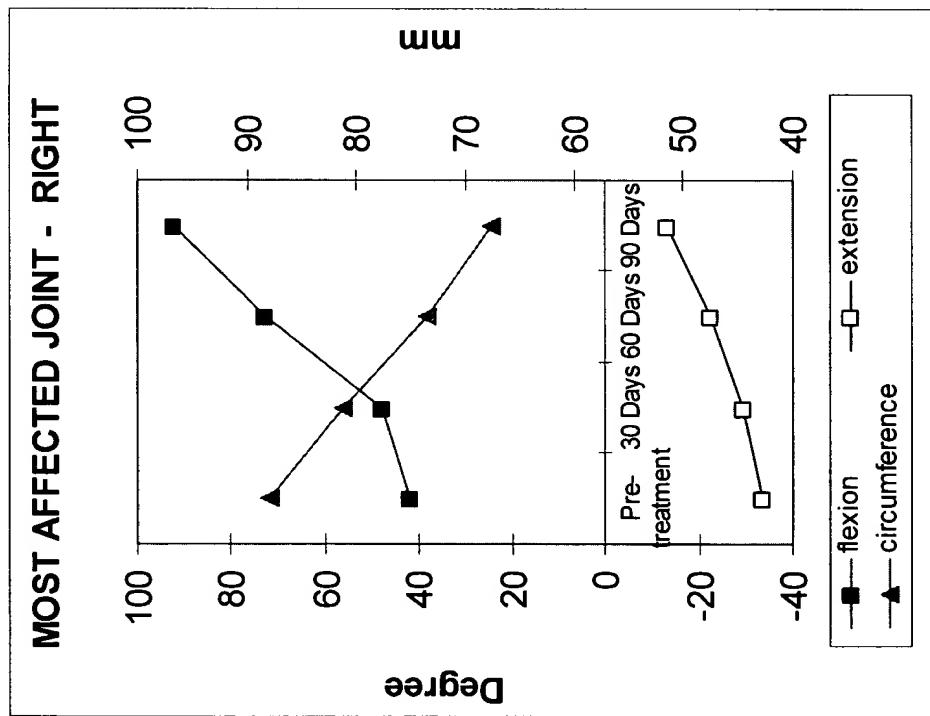

Fig. 4A

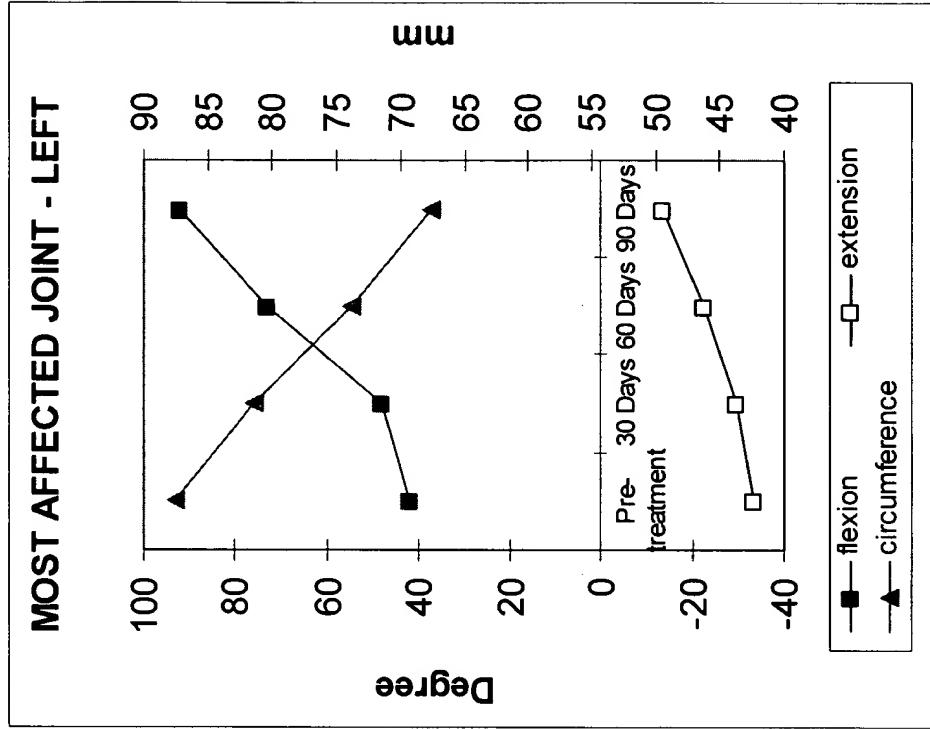

Fig. 4B

Title: Method for Treating Autoimmune Diseases
Inventor: Hirschman
Application No. 09/316,624
Attorney Docket No. 11530-018-999

7/7

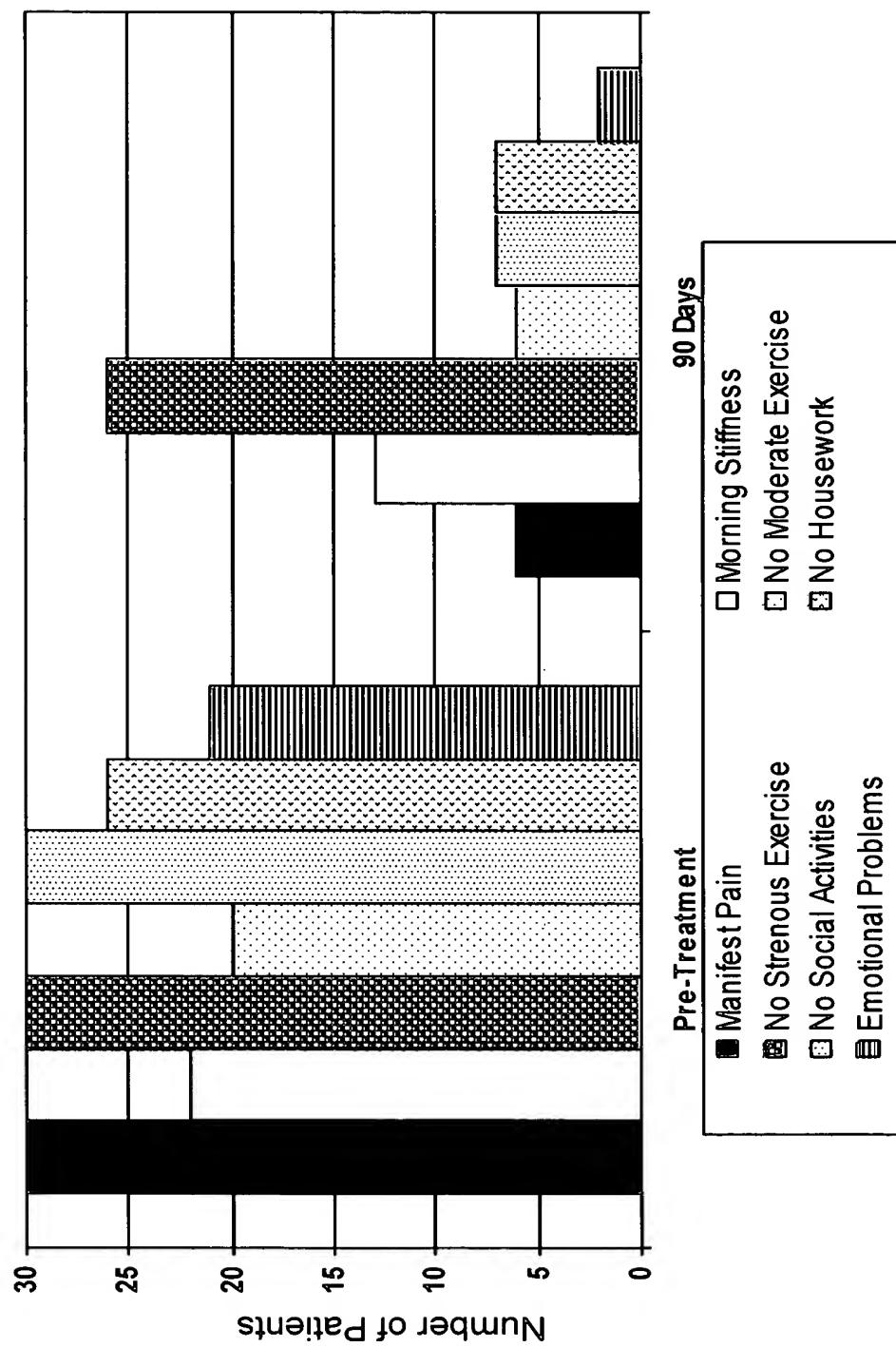

Fig. 5